Expanding the clinical phenotype of autosomal dominant dyskeratosis congenita caused by *TERT* mutations

Dyskeratosis congenita (DC) is a hereditary disorder characterized by mucocutaneous manifestations, bone marrow failure, predisposition to malignancy, pulmonary and liver fibrosis and additional features.¹ Xlinked recessive, autosomal recessive and autosomal dominant (AD) forms of inheritance have been recognized.¹ Families with AD inheritance may have mutations in genes that encode either the RNA component (*TERC*) or reverse transcriptase component (*TERT*) of telomerase^{2,3} and they often lack the mucocutaneous features. Disease anticipation associated with progressive telomere shortening has been observed in these families.^{3,4} Mutations in *TERT* have also been identified in patients with isolated aplastic anemia⁵ and idiopathic pulmonary fibrosis.⁶

We identified a family of Iraqi Jewish origin with clinical features compatible with AD DC (Figure 1A, Table 1). In all the affected males, isolated thrombocytopenia was the presenting sign, followed by decreased RBC and/or WBC counts. Anticipation for aplastic anemia, premature greying of hair, pulmonary fibrosis and hepatic fibrosis was observed. The onset of the disease in males was earlier in each subsequent generation by 20-30 years. In 2 patients, cardiac abnormalities were detected: cardiac fibrosis in patient III-4 and cardiomegaly in patient III-7. The clinical features are summarized in Table 1.

While all 6 males in the family were severely affected, neither of the 2 females showed overt clinical manifestations of the disease except for premature grey hair in both and borderline RBC count in one of them. Death was due to respiratory failure or hepatic failure; one patient died as a result of myocardial infarction, a complication that has been noted once previously in AD DC in a TERC heterozygote.⁴ No malignancies were observed. Height was normal.

Analysis of the TERC gene showed no abnormality. TERT gene analysis revealed a novel heterozygous missense mutation (c.1892 G>A; p.Arg631Gln), which creates a Pst I site that is not present in the normal gene (Figure 1B). The mutation affects a highly conserved residue in motif 2 of the RT domain of the protein and is very likely to disrupt the function of the enzyme. It has not been observed in 282 healthy controls from various ethnic groups⁵ and in 200 chromosomes of Iraqi Jewish origin. Telomere length measurement using the T/S ratio obtained by real-time PCR⁷ showed that the four available heterozygous individuals had significantly short telomeres (p < 0.01), when compared with 16 age and sex-matched controls; this was not the case for the normal family members (Figure 1c). Heterozygotes with and without clinical symptoms did not show any difference in telomere length, by T/S ratio measurement or by Southern blot analysis (Figure 1D). While it has been shown that shortening of telomeres underlies the pathogenesis of DC and that the severity of the disease correlates with the length of the telomeres, this family demonstrates that telomere length alone cannot serve as a predictor of the disease severity.

We observed several clinical features that have not been described previously in DC and that are of importance in the clinical management of the patients and

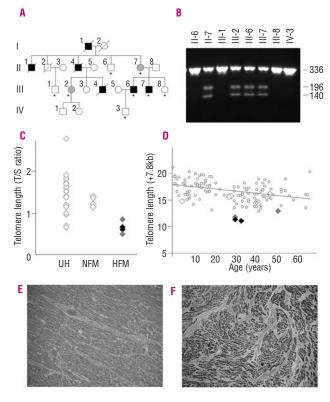

Figure 1. (A) Pedigree of the family. Affected individuals are indicated in black. Asymptomatic female carriers are indicated in grey. Genetically tested individuals are indicated by an asterisk. (B) Agarose gel electrophoresis of Pst I digestion products of exon 4 of the TERT gene from family members, as indicated. The two smaller fragments are seen when the mutation is present. (C) Telomere length distribution in the normal and heterozygous family members compared with healthy control individuals. UH: unrelated healthy individuals; NFM: normal family members; HFM: heterozygous family members. The grey diamonds are the asymptomatic individuals, while the black diamonds are the affected individuals. (D) Telomere length measurement by Southern blot analysis. Healthy controls are shown as open circles, with a line of best fit drawn through these points. The family members are shown as diamonds shaded as in panel. (C) (E) Thin fibrous septa in myocar-dial interstitium (H&E x 100). (F). Masson-trichrome stain highlights interstitial fibrosis (blue-green) (magnification x 100).

genetic counseling. In patient III-4, cardiac fibrosis was observed at *post-mortem* examination, although clinically it was asymptomatic. Gross examination of the heart of patient III-4 confirmed weight was 272 grams. No macroscopic pathological changes were seen. On microscopic examination, diffuse mild interstitial fibrosis was observed, highlighted by Masson-trichrome stain (Figure 1E,F). Mild focal myocyte hypertrophy was also noted. In patient III-7, dilated cardiomyopathy was detected by echocardiography. Although cardiac abnormalities have not been described in DC patients, the role of telomerase in cardiac muscle cell growth and survival has been shown to be important in mice.8 TERC null mice display premature aging symptoms including heart dysfunction.⁹ The frequency of cardiac fibrosis in patients with DC caused by TERT mutations has still to be determined in a larger cohort of patients.

Another unusual clinical observation was different disease expressivity in females compared with males. Severely affected females have been previously reported in families with *TERT* mutations^{3,4,10} with no differ-

ences in disease severity between males and females. In our family, severe disease was observed in males, while the heterozygous females were healthy at the time of examination; individual II-7 was healthy at the age of 52 years, while her two sons showed the first signs of the disease at the age of 16-17 years. In generation III, affected males (III-6 and III-7) had abnormal blood counts from the age of 16-17 years, while the 33-yearold female in the same generation (III-2) showed only borderline low RBC counts with no additional clinical symptoms. Interestingly, the frequency of *TERT* mutations in sporadic patients with aplastic anemia was found to be higher in males than in females; the mutation was identified in 10 males and only 4 females.^{9,11} This finding suggests lower penetrance in females, although only a small number of patients have been studied here.

Splenomegaly is not considered an important clinical feature of DC and has only rarely been described.¹² In our family, 3 of the patients demonstrated splenomegaly from a very young age. There was no evidence for portal vein thrombosis, Epstein-Barr virus or cytomegalovirus infection or hemolytic disease. Therefore, the reason for splenomegaly in DC remains obscure.

To summarize, a consistent and recognizable pattern of clinical features, including restrictive pulmonary disease caused by pulmonary fibrosis, hepatic dysfunction or failure caused by hepatic fibrosis, thrombocytopenia or aplastic anemia and splenomegaly, combined with a positive history of premature greying of hair should facilitate early diagnosis of DC. The absence of skin and nail changes and an AD inheritance pattern should raise suspicion of the presence of *TERT* mutations. In addition to evaluation of the pulmonary, hepatic and hematopoetic systems, examination for detection of cardiac abnormalities should be carried out. Since several inheritance patterns are possible in DC, it is important to be aware that asymptomatic female carriers can escape clinical detection and, therefore, their risk of having affected offspring might be underestimated.

Lina Basel-Vanagaite,⁴² Inderjeet Dokal,³ Hannah Tamary,²⁴ Abraham Avigdor,⁵ Ben Zion Garty,³⁶ Alexander Volkov,⁷ and Tom Vulliamy³

'Schneider Children's Medical Center of Israel and Raphael Recanati Genetics Institute, Rabin Medical Center, Beilinson Campus, Petah Tikva, Israel; 'Sackler Faculty of Medicine, Tel Aviv University, Tel Aviv, Israel; 'Academic Unit of Paediatrics, Institute of Cell and Molecular Science, Barts and the London School of Medicine and Dentistry, UK; 'Pediatric Hematology-Oncology, Schneider Children's Medical Center of Israel, Petah Tikva, Israel; 'Division of Hematology and Bone Marrow Transplantation, Chaim Sheba Medical Center, Tel-Hashomer, Israel; 'Department of Pediatrics B, Schneider Children's Medical Center of Israel, Petah Tikva, Israel; 'The Department of Pathology, Chaim Sheba Medical Center, Tel-Hashomer, Israel

Acknowledgments: the authors thank Dr. Gabrielle J. Halpern for her assistance with editing the manuscript. We thank the family members and the Wellcome Trust for financial support. Key words: dyskeratosis congenita, TERT, cardiac fibrosis, anticipation, telomere shortening.

Correspondence: Lina Basel-Vanagaite, M.D., Ph.D., Raphael Recanati Genetics Institute, Rabin Medical Center, Beilinson, Campus, Petah Tikva, 49100, Israel. Phone: international +972.3.9377659. Fax: international +972.3.9377660. E-mail: basel@post.tau.ac.il

References

- 1. Dokal I. Dyskeratosis congenita in all its forms. Br J Haematol 2000;110:768-79.
- Vulliamy T, Marrone A, Goldman F, Dearlove A, Bessler M, Mason PJ, et al. The RNA component of telomerase is mutated in autosomal dominant dyskeratosis congenita. Nature 2001;413:432-5.
- Armanios M, Chen JL, Chang YP, Brodsky RA, Hawkins A, Griffin CA, et al. Haploinsufficiency of telomerase reverse transcriptase leads to anticipation in autosomal dominant dyskeratosis congenita. Proc Natl Acad Sci USA 2005; 102: 15960-4.
- Vulliamy T, Marrone A, Szydlo R, Walne A, Mason PJ, Dokal I. Disease anticipation is associated with progressive telomere shortening in families with dyskeratosis congenita due to mutations in TERC. Nat Genet 2004;36:447-9.
- 5. Yamaguchi H, Calado RT, Ly H, Kajigaya S, Baerlocher GM, Chanock SJ, et al. Mutations in TERT, the gene for telomerase reverse transcriptase, in aplastic anemia. N Engl J Med 2005;352:1413-24.
- Armanios MY, Chen JJ, Cogan JD, Alder JK, Ingersoll RG, Markin C, et al. Telomerase mutations in families with idiopathic pulmonary fibrosis. N Engl J Med 2007;356:1317-26.
- 7. Cawthon RM. Telomere measurement by quantitative PCR. Nucleic Acids Res 2002;30:e47.
- 8. Oh H, Schneider MD. The emerging role of telomerase in cardiac muscle cell growth and survival. J Mol Cell Cardiol 2002;34:717-24.
- 9. Fuster JJ, Andrés V. Telomere biology and cardiovascular disease. Circ Res 2006;99:1167-80.
- Savage SA, Stewart BJ, Weksler BB, Baerlocher GM, Lansdorp PM, Chanock SJ, et al. Mutations in the reverse transcriptase component of telomerase (TERT) in patients with bone marrow failure. Blood Cells Mol Dis 2006;37:134-6.
- Vulliamy TJ, Walne A, Baskaradas A, Mason PJ, Marrone A, Dokal I. Mutations in the reverse transcriptase component of telomerase (TERT) in patients with bone marrow failure. Blood Cells Mol Dis 2005;34:257-63.
- Kawaguchi K, Sakamaki H, Onozawa Y, Koike M. Dyskeratosis congenita (Zinsser-Cole-Engman syndrome). An autopsy case presenting with rectal carcinoma, non-cirrhotic portal hypertension, and Pneumocystis carinii pneumonia. Virchows Arch A Pathol Anat Histopathol 1990;417: 247-53.

Citation: Basel-Vanagaite L, Dokal I, Tamary H, Avigdor A, Zion Garty B, Volkov A, Vulliamy T. Expanding the clinical phenotype of autosomal dominant dyskeratosis congenita caused by TERT mutations. Haematologica 2008 June; 93(6):943-944. doi: 10.3324/haematol.12317