Table 1. Clinical features.

Pts	Sex/Age	Involved Nodes	Symptoms	Abnormal laboratory test	Therapy	Time from diagnosis to recovery
1	F/36	Left, cervical	Fever	ESR	Antibiotic+steroids	Six weeks
2	M/53	Cervical, axillary	Fever, fatigue	ESR	Antibiotic	Four weeks
3	F/31	Cervical	Fever, fatigue, sweats, cough	-	-	Six weeks

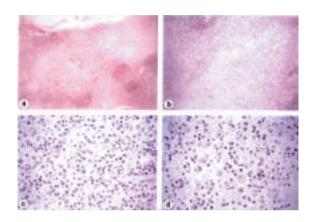

SLE.^{3,8-9} Therefore, prolonged follow-up of patients with KFD to reveal possible connections with SLE is suggested. The prevalence of the disease may be underestimated, since the spontaneous regression of the symptoms may hinder the diagnosis in some cases. All our patients were resident in rural areas surrounding the city, 20-30 km away from each other. We have found only two other cases of KFD from Italy reported in the literature; one was a patient with AIDS.4,10 Thus, no estimate of the incidence of KFD in Italian populations can be attempted. We do not know whether the identification of three cases over a few years in a relatively restricted area is a casual event, possibly related to a greater attention to this disease, or whether it indicates the existence of local factors responsible for an endemic spread. Our patients recovered in about six weeks; neither relapse nor onset of other diseases has been observed with follow-ups of sixty-three, fifteen and thirteen months, respectively.

> Lidia F.E. Santoro, Amalia De Renzo, Renato Silvestri,* Gennaro De Rosa, Guido Pettinato,* Bruno Rotoli

Division of Hematology, "Federico II" University Medical School; *Department of Pathology, Division of Internal Medicine Fatebenefratelli Hospital, Naples, Italy

Key words

Adenopathy, necrotizing lymphadenitis, Kikuchi-Fujimoto disease

Figure 1 (left). Typical lymph node histology of Kikuchi-Fujimoto disease (case #1).

a) lymphoid tissue with multiple nodular necrotic foci; b) a necrotic area adjacent to a normal follicle; c) a necrotizing lesion with karryorrhectic nuclear debris; phagocytizing histiocytes and a few lymphocytes; neutrophils are absent; d) a necrotic area containing lymphocytes, histiocytes and nuclear debris.

Correspondence

Bruno Rotoli, M.D., viale Augusto 148, 80125 Naples, Italy. Phone: international +39-081-7462068 – Fax: international +39-081-7462165.

References

- Kikuchi M. Lymphadenitis showing focal reticulum cell hyperplasia with nuclear debris and phagocytosis. Nippon Ketsueki Gakkai Zasshi 1972; 35:379-80.
- Fujimoto Y, Kozima Y, Yamaguchi K. Cervical subacute necrotizing lymphadenitis: a new clinicopathologic entity. Naika 1972; 20:920-7.
- 3. Turner RR, Martin J, Dorfman RF. Necrotizing lymphadenitis: a study of 30 cases. Am J Surg Pathol 1983; 7:115-23.
- 4. Pileri S, Kikuchi M, Helbron D, Lennert K. Histiocytic necrotizing lymphadenitis without granulocytic infiltration. Virchows Arch 1982; 395:257-71.
- 5. Tsang WYW, Chan JKC, Ng CS. Kikuchi's lymphadenitis: a morphologic analysis of 75 cases with special reference to unusual features. Am J Surg Pathol 1994; 18:219-31.
- Chamulak GA, Brynes RK, Nathwani BN. Kikuchi-Fujimoto disease mimicking malignant lymphoma. Am J Surg Pathol 1990; 14: 514-23.
- Sumiyoshi Y, Kikuchi M, Ohshima K, et al. Human herpesvirus-6 genomes in histiocytic necrotizing lymphadenitis (Kikuchi's disease) and other forms of lymphadenitis. Am J Clin Pathol 1993; 99:609-14.
- Kuo T. Kikuchi's disease (histiocytic necrotizing lymphadenitis): a clinicopathologic study of 79 cases with an analysis of histologic subtypes, immunohistology, and DNA ploidy. Am J Surg Pathol 1995; 19:798-809.
- Biasi D, Caramaschi P, Carletto A, et al. Three clinical reports of Kikuchi's lymphadenitis combined with systemic lupus erythematous. Clin Rheumatol 1996; 15:81-3.
- Pasquinacci S, Donisi PM, Cavinato F, Belussi F. Kikuchi's disease in a patient infected with AIDS. AIDS 1991; 5:235.

α -interferon as induction and maintenance therapy in hairy-cell leukemia: a long-term follow-up analysis

Sir,

The treatment of hairy cell leukemia (HCL) has improved greatly over the last two decades thanks to the introduction of first IFN^{1,2} and later new purine analogs.^{3,4} In particular the latter have revolutionized prognosis of HCL by increasing the number of long term complete responses. 5 The real impact on overall survival, however, is not yet clear. In this study the long term outcome of a cohort of patients treated with IFN is reported. Sixty-four patients observed between 1980 and 1996 with a histologic diagnosis of HCL, including 11 patients who had undergone splenectomy, received IFN 3MU ×3/week for 12-18 months as first line treatment. The overall response rate was 91%. Sixty-five percent achieved PR and 26% went beyond PR (13% CR and 13% GPR) (Table 1). Forty-one patients (71%) were administered IFN 3 MU/week as maintenance therapy after first line therapy (Table 1). After IFN induction therapy 20 patients relapsed and were retreated (8 under maintenance). Twenty-six patients received a second course of treatment (6 non responders and 20 relapsed after first line therapy). IFN, 2CdA, and DCF were similarly effective, with 2CdA and DCF producing higher CR and GPR rates than IFN. IFN as second line therapy (employed in patients who had previously responded to IFN) produced an overall response rate (90%) identical to that which had been observed in first line therapy. In October 1998 the median follow-up for surviving patients was 97 months. Figure 1 reports the ten year projected survival of patients achieving objective response to first line therapy (CR and GPR 100%; PR 95%) and that of non responders (NR) and clearly shows that the type of response does not affect survival.

Figure 2 shows that patients receiving IFN maintenance after IFN first line therapy had a statistically higher PFS than those not receiving maintenance therapy (p < 0.01).

During the last few years 2-CdA has emerged as the treatment of choice for HCL patients. However the possible effects of the profound and protracted immunosuppression caused by the drug are not completely known, thus caution is required.⁶

The results of our experience confirm that IFN is still an excellent treatment for HCL patients, producing 91% of objective responses, while having a low toxicity. In particular, IFN is not associated with an increased incidence of autoimmune diseases . As already pointed out, ⁷ IFN induced responses were mostly partial. The type of response does not, however, affect survival since patients achieving CR/GPR and PR had a ten year projected survival probability of 100% and 95%, respectively. The series by Rai⁸ and

Table 1. Patients' features and outcome.

No. M/F Mean age (range)	64* 66/16 52	(23-73)
Spleen size - cm under costal rib (range) % pts with splenomegaly	8 55	(0-24)
Hb g/dL Ht % pts with Hb < 10 g/dL	11 33 40	(4-14) (10-46)
WBC $\times 10^{9}/L$ (range) % pts. with WBC $< 3 \times 10^{9}/L$	5 51	(1-17)
Plt $\times 10^9$ /L (range) % pts with Plt $< 100 \times 10^9$ /L PMN % (range) L % (range) M %(range)	93 68 27 58 6	(20- 390) (6-55) (9-83) (2-15)
% peripheral blood HCs (range) % pts with HCs in peripheral blood % Bone marrow cellularity (range) % Bone marrow HC infiltration (range) HCl (range)	32 50 56 50 0.31	(0-87) (5-92) (5-95) (0.01-1)
NR Overall responses PR GPR CR	6(9%) 58 (91%) 42 (65%) 8 (13%) 8 (13%)	
PR-GPR-CR progression free period° Mean survival of PR-GPR-CR (months) Mean survival of SD-PD	41-59-71 76-91-100 57	

^{*}preceded by splenectomy in 11; °41/58 (71%) received IFN maintenance therapy: response duration in maintained pts = 65 months (7-144); response duration in non maintained pts: = 42 months (9-72). HCl = hairy cell index; GPR = good partial response.

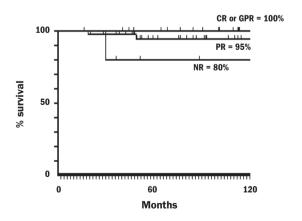

Figure 1. Survival according to type of response to first line IFN therapy.

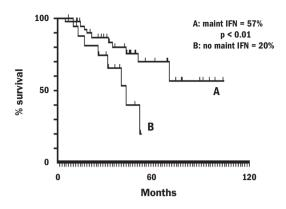

Figure 2. Progression free survival after first line IFN therapy, according to IFN maintenance therapy.

Zaja⁹ also yielded similar results. A statistically significant lengthening of PFS was the result of IFN maintenance therapy, as already reported.¹⁰

Our experience, although limited, confirms the efficacy of purine analogs as second line therapy.

In agreement with Rai et al.8 the very high projected survival probability of our series can be explained mainly by a two step therapeutic strategy made up of IFN first line therapy and purine analog salvage treatment for IFN resistant patients. Considering on the one hand our results and the reported good outcome of patients receiving IFN first,^{7,8} and, on the other hand, the high CR rate and the prolonged survival obtained with front line purine analog therapy, the problem of defining a recommended first line therapy for HCL remains unsolved.

In conclusion, although the therapeutic emphasis in HCL has recently shifted to 2-CdA and DCF, IFN remains a therapeutic choice for this disease. We confirm that IFN is effective and tolerable and prolonged, reduced dosage administration may produce a long progression free period. We also confirm that achieving CR has no primary relevance in disease control and that good use of therapeutic resources may assure HCL patients a survival which is comparable to that of the normal, healthy population.

Marino Clavio, Bahman Masoudi, * Mauro Spriano, * Salvatore Casciaro, Marco Gobbi, Eugenio E. Damasio *

*I Division of Hematology, Chair of Hematology DIMI, Azienda Ospedale S. Martino and Cliniche Universitarie Convenzionate, Genoa, Italy

Key words

Hairy cell leukemia, α -interferon

Correspondence

E.E. Damasio, I Division of Hematology, Azienda Ospedale S. Martino e Cliniche Universitarie Convenzionate, largo R. Benzi 10, 16132 Genoa, Italy. Phone +39-010-5552557. Fax +39-010-5556609 – E-mail: edamasio@smartino.ge.it

References

- Quesada JR, Reuben J, Mamming JT, et al. Alpha interferon for induction of remission in hairy cell leukemia. N Engl J Med 1984; 310:15-8.
- 2. Federico M, Chisesi T, Lauria F, et al. Human lymphoblastoid interferon as initial therapy in hairy cell leukemia: a multicentre study in non splenectomized patients. Br J Haematol 1988; 72:54-6.
- 3. Spiers ASD, Moore D, Cassileth PA, et al. Remission in hairy cell leukemia with pentostatin (2'-deoxycoformycin). N Engl | Med 1987; 316:825-30.
- Piro LD, Carrera CJ, Carsont DA, et al. Lasting remissions in hairy cell leukemia induced by a single infusion of 2-chlorodeoxyadenosine. N Engl J Med 1990; 332: 1117-21
- 5. Kraut EH, Grever M, Bouroncle BA. Long term follow up of patients with hairy cell leukemia after treatment with 2'-deoxycoformycin. Blood 1994; 12:4061-3.
- Seymour J, Kurzrock R, Freireich EJ, et al. 2-chlorodeoxyadenosine induces durable remissions and prolonged suppression of CD4+ lymphocyte counts in patients with hairy cell leukemia. Blood 1994; 83: 2906-11.
- 7. Capnist G, Federico M, Chisesi T, et al (for the Italian Cooperative Group of Hairy Cell Leukemia). Long term results of interferon treatment in hairy cell leukemia. Leuk Lymphoma 1994; 14:457-64.
- Rai KR, Davey F, Peterson B, et al. Recombinant α-2binterferon in therapy of previously untreated hairy cell leukemia: long term follow-up results of study by Cancer and Leukemia Group B. Leukemia 1995; 9:1116-20.
- Zaja F, Fanin R, Silvestri F, Russo D, Infanti L, Baccarani M. Retrospective analysis of 34 cases of hairy cell leukemia treated with interferon-α and/or 2-chlorodeoxyadenosine. Haematologica 1997; 82:468-70.
- Frassoldati A, Lamparelli T, Federico M, et al. Hairy cell leukemia: a clinical review based on 725 cases of the Italian cooperative group (ICGHCL). Leuk Lymphoma 1994; 13:307-16.

Screening for hemoglobinopathies in neonates in Argentina

Sir,

So far there is very little published information about the distribution of hemoglobinopathies in Argentina. Historically the Argentine population is predominantly composed of individuals of Spanish, Aboriginal and mixed ancestry. There was an important wave of Italian immigration between 1876-1925, when 2,145,000 Italians arrived in our country, and another between 1947-1951 when a further 400,000 arrived. These immigrants settled especially in the provinces of Buenos Aires, Santa Fe, Cordoba, Mendoza and Entre Rios. The population under study comes from the city of Rosario, in the south of Santa Fe.

One thousand unselected, umbilical cord blood samples collected with EDTA from consecutive neonates (Hospital Provincial del Centenario), were submitted daily to: identification of unstable hemo-